Introduction to the LANAP protocol for the treatment of periodontitis

Author_Robert H. Gregg II, DDS

c.e. credit part 1

This article qualifies for C.E. credit. To take the C.E. quiz, log on to *www.dtstudyclub. com.* The quiz will be available Sept. 17.

_The breakthrough LANAP* protocol of-fers many advantages over conventional flap periodontal surgery or scaling and root planing for the treatment of periodontitis. This no-cut, no-sew technique is bringing revolutionary outcomes into the treatment rooms of general dentists and periodontists alike, allowing the profession to battle against a disease that threatens the health of more than 80 percent of Americans. This overview explains what the LANAP procedure is, how it works and what clinical trials are showing about the exciting results this strict protocol can achieve for patients with gingivitis, "garden variety" periodontitis — and even the most extremely severe forms of gum disease.

Most Americans — about 80 percent — suffer with gum disease on some level, according to the U.S. surgeon general. Michael Newman, DDS, PhD, says that only 3 percent of the 100 million-plus Americans with moderate to severe periodontal disease are treated each year, which means an increasing number of worsening cases appear in general dental practices across the country every day. The growing threat requires a greater number of general dentists to take the lead in properly performing a periodontal probing exam. Still, for many offices, the challenge lies in persuading the patient to seek treatment via referral to a periodontist.

A growing number of general practitioners have reached a frustration threshold, seeing one patient after another who either continues with poor gum health or seeks treatment from a periodontist and achieves results that ultimately leave much to be desired. Some of these dentists have discovered a treatment protocol that allows them to take action and provide patients improved care — without even referring them out of the practice. The treatment is achieving unsurpassed results not otherwise attainable with conventional techniques.

Widely known to be closely linked with heart disease and strokes, periodontitis has now been fingered as the cause in a full-term baby's death.² It is believed that the mother's gum disease introduced fatal bacteria to her womb. In an age of burgeoning technology, the news stories linking gum disease to more disastrous results are inevitable. As the dangerous consequences of gum disease become increasingly clear, more dental clinicians must take the reins in educating patients and ensuring their successful treatment.

Dental practitioners have used free-running (FR) pulsed Nd:YAG lasers for longer than 20 years, but only recently has the laser been combined with a specific, successful protocol and research-proven operating parameters to achieve FDA clearance and a track record of success in university-based clinical studies for its efficacy at "cementum-mediated new PDL attachment to the tooth root surface in the absence of long junctional epithelium."^{3,4} The protocol has shown consistent probe depth reduction, histological and clinical new attachment, and radiographic bone growth for periodontally involved teeth with no elevation of the periosteum and minimal patient discomfort.⁵⁻⁷

Its greatest potential may lie in patients' will-ingness to accept treatment and comply. With 97 percent refusing current protocols, a no-cut, no-sew solution has meant a flock of new patients willing to seek treatment for their gum disease from those dentists who choose to offer the LANAP protocol.

_What is the LANAP protocol?

The procedure combines the PerioLase MVP-7 Free-Running (FR) pulsed Nd:YAG laser with a strict, specific, research-proven protocol that has achieved FDA clearance for the treatment of all forms of gum

disease — from early detection to so-called "hopeless" teeth. The breakthrough is called laser assisted new attachment procedure (LANAP), and it has left a trail of healthy patients in its wake for the inventors of the protocol, Dr. Robert H. Gregg II and Dr. Delwin K. McCarthy, as well as more than 1,000 dentists and specialists who have learned the procedure from the Institute for Advanced Laser Dentistry (IALD).

Gregg and McCarthy pioneered the use of the FR pulsed Nd:YAG laser in treating gum disease in the 1990s. They were astounded by their ability to regenerate bone growth (routine 50 percent defect fill) and stimulate new attachment for their patients with severe gum disease. The results were too good to keep to themselves. The pair continued to fine-tune the procedure after patenting it so they could share it with peers and envision a goal for the new gold standard for the treatment of gum disease across the country.

_The LANAP treatment protocol

Designed and refined for 10 years, the LANAP technique's specific clinical steps must be performed properly and in precise order to achieve consistent positive outcomes. The key steps, in order, make up the patented portion of the technique and are the crux of why the LANAP protocol is so successful. The procedure may be performed in all four quadrants in a single appointment, but for patient comfort and case control, laser treatment is typically limited to no more than two non-adjacent quadrants per visit, with several days between visits.

First, the patient is profoundly anesthetized with local anesthetic so that the patient's pocket depths can be probed down to the level of intra-osseous defects (bone sounding). The thin optic fiber is then used parallel to the root surface, to effect the pocket wall. Next, an EMS ultrasonic scaler removes calcified plague and calculus adherent to the root surface. The first pass with the laser, called laser troughing, is accomplished with the short duration pulse. The FR pulsed Nd:YAG laser is used to achieve optimal reduction of microbiotic pathogens (antisepsis) within the periodontal sulcus and surrounding tissues. Perio pathogens and pathologic proteins are selectively destroyed by the laser's light energy, providing an antiseptic surgical environment that allows healing following the laser hemostasis step.8-15

The technique uses selective photothermolysis to remove the diseased, infected and inflamed pocket epithelium while preserving healthy connective tissue, literally separating the tissue layers at the level of the rete pegs and ridges. 8-11 The practitioner is able to achieve both tissue ablation and antiseptic hemostasis with extreme precision by varying the laser's energy density, pulse duration and rate of repetition. The laser assists in the destruction of perio pathogens

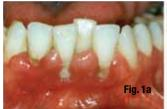

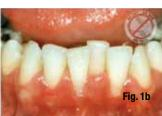

while preserving the healthy tissue, allowing for less post-operative discomfort and a much shorter postsurgical recovery perception for the patient.

At this point, a second pass is completed to finish debriding the pocket and achieve hemostasis with a thermal fibrin clot. Gingival tissue is compressed against the root surface as necessary to close the pocket and aid with formation and stabilization of the fibrin clot. No sutures or surgical glue is needed. Mobile teeth above class II mobility are splinted. Occlusal adjustments are performed to remove interferences, minimize trauma, and provide balance to long axis forces and are considered an essential component of the LANAP protocol.

Finally, post-operative instructions specific to the LANAP protocol, diet guidelines and oral hygiene instructions are explained and their importance is stressed, and continued periodontal maintenance is scheduled. Patients are monitored at one week, 30 days and then every three months for periodontal maintenance. No subsequent probing is performed for at least six months to a year, to allow sufficient healing time for the cementum-fiber PDL interface.

_Harnessing the LANAP protocol's results

The availability of a procedure that eliminates cutting and sewing without gum recession is changing the standard of care for periodontitis treatment. Not only is there a treatment protocol that is universally accepted by patients, but it also represents an option that includes both specialists and general practitioners in the solution. A general practitioner who may be reluctant to perform invasive surgery may welcome the opportunity to treat such an overwhelming health issue without referring patients elsewhere. Alternatively, the LANAP protocol practiced by periodontic specialists, becomes a more attractive referral for general practitioners and their patients.

Those who choose to embrace the LANAP protocol do so with a support system in place. Clinicians are required to undergo extensive training and adhere to the protocols that have proven successful before performing the LANAP technique. Millennium Dental Technologies, the manufacturer of the PerioLase MVP-7, requires clinicians satisfactorily complete a three-day lecture course and live, hands-on patient

Fig. 1a, 1b_ Before LANAP (1a) and nine days after LANAP (1b). (Photos/ Provided by Robert H. Gregg II, DDS)

Fig. 2_ Pre-LANAP, April 2009.

Fig. 3_ Post-LANAP, May 2010.

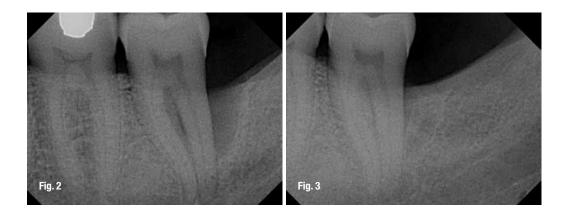

treatment and patient response before the company will ship the laser and all the essential elements of the protocol. Additional study follows the initial training.

The science behind the LANAP protocol

Early LANAP protocol research showed consistent mean pocket depth reduction (nearly 50 percent) and improved bone density (38 percent) in an eight-year retrospective study of the protocol's earliest clinical results. The Emago imaging system demonstrated that 100 percent of these cases showed bone density increases. The procedure has also proven effective at reducing pocket depth without gingival recession over a six-month period.^{16,17}

In the fourth-largest human histological study in the perio regeneration literature (with a control group), the LANAP protocol using the PerioLase MPV-7 was compared to a blinded examiner (clinical) conventional scaling and root planing without laser assistance. Twelve teeth were removed en bloc and examined by a blinded histologist. When the blinded code was broken, all teeth treated with the LANAP protocol demonstrated 100 percent cementum-mediated new periodontal ligament attachment to the previously periodontally affected tooth roots in all six of the LANAP-treated teeth and in the absence of long junctional epithelium.^{8,11} These results are unique in the perio literature.

Given its unique, predictably regenerative results, it should come as no surprise that the LANAP protocol has inspired its share of imitators. As yet, those copycat protocols have no science to support their continued use. The patented LANAP protocol is the only peer-reviewed and FDA-cleared approach that is proven successful at treating mild, moderate and especially severe periodontitis.

_LANAP protocol vs. cut-and-sew procedures

The successful treatment of periodontal disease requires thorough debridement of the root surface.

Pockets of 5 mm or greater depth make it difficult to remove subgingival plaque and calculus. Surgical intervention allows access and visualization for scaling and root planing in these deep pockets. While scalpel surgery can accomplish such access and visualization, it can also result in attachment loss, gingival cratering and gingival recession. 19–22 Additionally, the associated pain and discomfort can be deterrents. 23

In any case, many general practitioners would never consider performing conventional flap surgery because of its invasive nature.

LANAP treatment, while an exceptional alternative, is not without its drawbacks. The predominant issues involve cost and time. The initial financial outlay for the laser equipment can be cost-prohibitive for some practices.

Similarly, dental clinicians must be willing and able to take time away from the office to undergo procedural training and learn LANAP treatment with live patients. Following the training, and as with anything new, there can be a learning curve as clinicians grow comfortable and begin to excel at treating patients with LANAP procedures.

For now, cut-and-sew techniques remain the standard of care and additional study will be required to persuade many professionals that any laser system provides clinical value surpassing scaling and root planing techniques and conventional surgical treatment.24 Cautious experts warn that the improper use of the Nd:YAG laser can have detrimental effects on the root surface ranging from heat cracking to charring, cementum meltdown and crater formation.²⁵ These negative outcomes are not typical with adherence to current LANAP protocols and thus far appear to result from improper laser settings. Studies continue, and most researchers agree that laser or laser-assisted pocket therapy is expected to become a new technical modality in periodontics.²⁶

The LANAP treatment protocol achieves the same access to the problem that root planing and scaling or conventional flap surgery does, but it achieves its

success differently. The practitioner uses a quartz fiber in place of a scalpel to achieve both tissue ablation and antibiotic properties. No cutting means a significantly more comfortable recovery.

Patients typically remain on a soft diet for several days to a week following LANAP treatment and are instructed to avoid brushing at the surgical site for that period.

_Conclusion

Whereas treatment outcomes with conventional modalities may be variable, in stark contrast the LANAP protocol allows clinicians to achieve predictable positive results — including three-dimensional regeneration of bone. Also, comfort levels associated with this minimally invasive treatment are substantially increasing patient acceptance rates.

Ongoing additional studies are expected to continue to underscore the LANAP protocol advantages and pave the way for its acceptance as a standard of care in treating patients with moderate to severe gum disease._

*LANAP is a registered trademark of Millennium Dental Technologies.

References

- Faculty Bio pages. UCLA School of Dentistry Web site. Michael G. Newman, BA, DDS, FACD, www.dent.ucla.edu/ bio/bio.asp?id=277. Accessed on March 13, 2008.
- 2. Carroll, Linda. Mother's gum disease linked to infant's death. www.msnbc.msn.com/id/34979552/. Accessed February 25, 2010.
- Myers TD, Myers WD, Stone RM. First soft tissue study utilizing a pulsed Nd:YAG dental laser. Northwest Dent. 1989;68: 14–17.
- 4. White JM, Goodis HE, Rose CL. Use of the pulsed Nd:YAG laser for intraoral soft tissue surgery. Lasers Surg Med. 1991;11:455–461.
- 5. Gregg RH II, McCarthy D. Laser periodontal therapy: case reports. Dent Today. Oct 2001;20:74–81.
- 6. Gregg RHII, McCarthy D. Laser periodontal therapy for bone regeneration. Dent Today. May 2002;21:54–59.
- 501(k)s final decisions rendered for July 2004 (PerioLase MPV-7, 510(k) number K030290). US FDA Center for Devices and radiological Health Web site. www.fda. gov/cdrh/510k/sumjul04.html. Updated August 9, 2004. Accessed January 2, 2008.
- 8. Yukna RA, Evans GH, Vastardis S, et al. Human periodontal regeneration following the laser assisted new attachment procedure. Paper presented at: IADR/AADR/CADR 82nd General Session; March 10–13, 2004; Honolulu, HI. Abstract 2411. iadr.confex.com/iadr/2004Hawaii/techprogram/abstract_47642.htm. Accessed January 2, 2008.

- Neill ME, Mellonig JT. Clinical efficacy of the Nd:YAG laser for combination periodontitis therapy. Pract Periodontics Aesthet Dent. 1997;9(suppl):1–5.
- 10. Gregg RH, McCarthy DK. Laser ENAP for periodontal ligament regeneration. Dent Today. 1998;17:86–89.
- 11. Gregg RH, McCarthy DK, Laser ENAP for periodontal bone regeneration. Dent Today. 1998;17:88–91.
- Midda M, Renton-Harper P. Lasers in dentistry. Br Dent J. 1991;170:343–346.
- Moritz A, Schoop U, Goharkhay K, et al. The bactericidal effect of Nd:YAG, Ho:YAG, and Er:YAG laser irradiation in the root canal: an in vitro comparison. J Clin Laser Med Surg. 1999;17:161–164.
- 14. Whitters CJ, Macfarlane TW, MacKenzie D, et al. The bactericidal activity of pulsed Nd:YAG laser radiation in vitro. Lasers Med Sci. 1994;9:297–303.
- Harris DM. Ablation of Porphyromonas gingivalis in vitro with pulsed dental lasers. Paper presented at 32nd Annual Meeting and Exhibition of the AADR; March 12–15, 2003; San Antonio, TX. Abstract 855. iadr.confex.com/ iadr/2003SanAnton/techprogram/abstract_27983.htm. Accessed January 2, 2008.
- Harris DM. Dosimetry for laser sulcular debridement. Laser Surg Med. 2003;33:217–218.
- 17. Harris DM, Gregg RH II, McCarthy DK, et al. Laser-assisted new attachment procedure in private practice. Gen Dent. 2004;52:396–403.
- 18. Isidor F, Karring T, Attstrom R. The effect of root planing as compared to that of surgical treatment. J Clin Periodontol 1984;11:669–681.
- Becker W, Becker BE, Ochsenbein C, Kerry G, Caffesse R, Morrison EC, Prichard J. A longitudinal study comparing scaling, osseous surgery, and modified Widman procedures. Results after one year. J Periodontol 1988;59:351–365.
- 20. Pihlstrom BL, Ortiz-Campos C, McHugh RB. A randomized four-years study of periodontal therapy. J Periodontol 1981;52:227–242.
- 21. Kaldahl WB, Kalkwarf KL, Patil KD, Dyer JK, Bates RE Jr. Evaluation of four modalities of periodontal therapy. Mean probing depth, probing attachment level, and recession changes. J Periodontol 1988;59:783–793.
- 22. Hill RW, Ramfjord SP, Morrison EC, Appleberry EA, Caffesse RG, Kerry GJ, Nissle RR. Four types of periodontal treatment compared over two years. J Periodontol 1981;52:655–662.
- 23. Curtis JW Jr, McLain JB, Hutchinson RA. The incidence and severity of complications and pain following periodontal surgery. J Periodontol 1985;56:597–601.
- 24. Matthews, Debora C. The truth about soft tissue lasers and nonsurgical periodontal therapy. JCDA 2010.
- Chanthaboury, Rachel, Irinakis, Tassos. The use of lasers for periodontal debridement: marketing tool or proven therapy? JCDA Oct 2005.
- Ishikawa, Isao; Aoki, Akira; Takasaki, Aristeo A.; Mizutani, Koji; Sasaki, Katia M; Izumi, Yuichi. Periodontology 2000 May 2009.

about the author

laser



Robert H. Gregg II, DDS, is a former faculty member at the UCLA School of Dentistry. He has been using lasers clinically since August 1990, including CO2, free-running pulsed (FRP) Nd:YAG, both single and variable pulsed; FRP Ho:YAG, surgical Argon, CW diodes and Er:YAG. He has given lectures both nationally and internationally on the subject of clinical laser applications, and he has conducted seminars for the UCLA Department of Continuing Education. In addition to authoring several peer-reviewed articles on the clinical applications of FRP Nd:YAG for endodontic and periodontal uses, he is an author of the Curriculum Guidelines and Standards for Dental Laser Education. Gregg has obtained his mastership and educator's certification in the Academy of Laser Dentistry. He has been appointed as a peer-review member of the Dentistry Today CE Editorial Board. He is a co-developer of the FDA-cleared PerioLase MVP-7 pulsed Nd:YAG laser, and is a founder of Millennium Dental Technologies. Gregg is also a co-developer and patent holder of the LANAP laser periodontitis treatment. He maintains a private practice where he sees patients. He is president and chairman of the board of Millennium Dental Technologies and president of the Institute for Advanced Laser Dentistry. He can be contacted through his website, www.lanap.com.