Laser-assisted new attachment procedure (LANAP)

Author_David Kimmel, DDS

c.e. credit part I

This article qualifies for C.E. credit. To take the C.E. quiz, log on to *www.dtstudyclub.com*.

_A historical perspective of the development of the laser-assisted new attachment procedure (LANAP) is presented in this article. The simplicity of the protocol is discussed, as well as its nuances. The concept of LANAP was born back in 1989 with Drs. Robert Gregg II and Del McCarthy. As with most general dentists battling with the day-to-day realities of periodontal disease, they were looking for an answer on how to better care for their patients. The reality at the time was that periodontal disease was difficult to treat and maintain. It was primarily based on older concepts of wound debridement and amputation. Once treated, relapse was common.

We know periodontal disease is a multifactorial disease process and patient behavioural routines can play a significant role. It is a wonder that

the conventional treatments worked as well as they did. Even when they did work, there often were significant secondary repercussions clinically as well as psychologically.

Clinically, many of these traditionally treated cases were difficult to restore whenever dental prosthetic treatment was needed and patients were often left with the compromised aesthetic result of a long tooth appearance.

Post-surgically, there was significant root surface exposure and with patients' increased life span and the

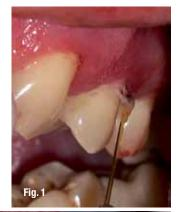

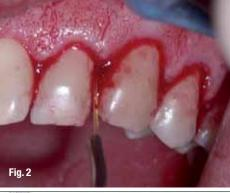

Fig. 1_Selective thermal ablation of epithelium. (Photos/Provided by Dr. David Kimmel)

Fig. 2_Formation of the stable fibrin clot.

Fig. 3_Periodontal charting.



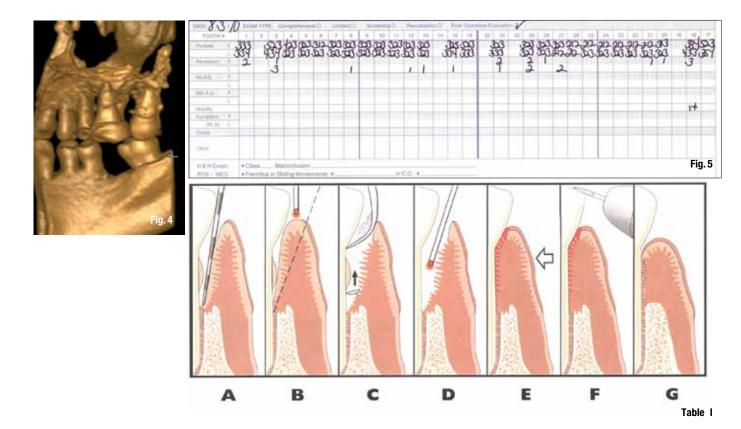

incidence of dry mouth, root caries can become a very difficult entity to control.

More problematic, is that psychologically many of these patients felt that the discomfort from the procedure and/or the residual tooth sensitivity after treatment was so great that they would not complete remaining areas that needed treatment or declined retreatment when they relapsed.

Further complicating matters, the patients would recant their experiences to friends and family, making case acceptance for periodontal treatment often a challenge.

During this same time, Drs. Gregg and McCarthy were involved in the early use of Nd:YAG lasers in dentistry. Confronted with patients not wishing to lose teeth and declining traditional surgery or extraction, they developed the LANAP protocol, which eventually led to its United States FDA clearance in 2004

In concept, the LANAP protocol is rather simplistic. The ultimate goal is to set up the periodontal environment to promote self-regeneration of the lost attachment and osseous structure that result from periodontal disease. Regeneration is a rather complex event and, as seen with guided tissue regeneration or scaling and root planning alone, can be very unpredictable. LANAP is predictable.

Clinically, those clinicians who have been using the LANAP protocol for some time know this, and its predictability was reinforced when new attachment was found on all the LANAP-treated teeth in the initial histology studies done by Dr Ray Yukna. LANAP is also a very safe protocol.

The use of the Nd:YAG laser has often been of concern by some owing to possible damage to root surfaces and the tissue attachment but, with a basic understanding of laser physics, laser–tissue interaction parameters were developed that enabled the use of an Nd:YAG in a very safe and effective manner. LANAP is also standardized. That is, before a doctor can obtain his laser he goes through three days of training: one day of laser physics and laser–tissue interaction and then two days of hands–on training with patients.

This is then followed up by two more separate days of treating patients to refine techniques and add other treatment modalities utilising the Nd:YAG. Because of the simplicity, predictability and standardisation of LANAP, it has become a very safe and effective way to treat periodontal disease. The simplicity of the LANAP protocol can be seen in Table I.

_The LANAP protocol

Step A

Patients undergo a full dental examination and treatment plan—as with all dentistry. If they have an appropriate diagnosis of Type III or greater periodontal disease, all treatment options are presented to the patient. The initial step of the LANAP protocol, after anesthesia has been administered, is bone sounding around each tooth. The objective is to de-

Fig. 4_ Pre-op CBT scan.

Fig. 5_Postop periodontal probing at 15 months.

Table I_The LANAP protocol.

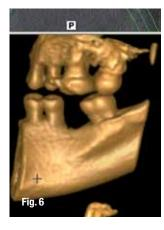

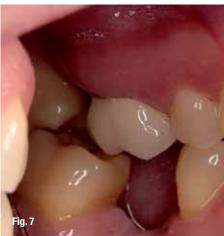

Fig. 6_CBT scan 15 months post-op LANAP.

termine areas of osseous defects that cannot be seen radiographically.

Fig. 7_Preop photograph.

Step B

This is the first time the laser is used. The objective of this step is to remove only diseased epithelium, to affect selectively bacteria associated with periodontal disease, to affect the calculus present, and to affect thermolabile toxins. The bacteria that are associated with periodontal diseases are pigmented and are found in the sulcus, within the root surface and within the epithelial cells.

One of the reasons for the predictability of this step is in the selection of a free-running pulsed Nd:YAG laser with a wavelength of 1,064 nm and pulsed in a range of seven different microseconds. The shorter 1,064 nm wavelength was selected for its affinity for melanin or dark pigmentation, unlike the longer wavelengths that are highly absorbed in water and would have a shallow depth of penetration.

This ability to increase the depth of penetration of the laser energy with minimal collateral damage is the reason that the diseased epithelium can be selectively removed without damage to the underlying tissue, leaving intact rete pegs.

The diode lasers are also known for this selective absorption in pigmented tissues, but the freerunning, pulsed Nd:YAG lasers differ in their ability to operate at very high peak powers in very short time-frames, which allows the Nd:YAG to have the greater depth of penetration and the lack of collateral damage (Fig. 1).

Step C

This step in the LANAP protocol is straightforward; it is just a matter of using the piezo-scalers to remove the calculus present on the root surfaces. The removal of calculus is believed to be easier after the interaction of the laser energy with the calculus. The first interaction of the laser results in the initial

formation of a mini-flap, thereby further assisting in the removal of calculus because of increased visibility and access to the calculus.

Step D

The next step again utilises the laser. This time the parameters are varied to enhance the ability to form a fibrin clot to close the mini-flap and to disinfect the site again. The formation of the stable fibrin clot is significant, as it is stable for approximately 14 days. The role of the fibrin clot is to keep the sulcus sealed against bacterial infiltration and to prevent the growth of epithelium down into the sulcus.

Other laser wavelengths not only lack the ability to form this stable fibrin clot, but also require repeated treatments to prevent epithelium growth down into the sulcus. The ability to select the laser-tissue interaction specifically is unique to the PerioLase MVP-7 (Millennium Dental Technologies).

Through the use of specific fiber sizes, energy, repetition rates, pulse durations and standardization of the energy at the fiber tip, this protocol can be followed in a predictable and reproducible manner. The high standard of training that each LANAP doctor receives also contributes to the predictability of this protocol and to its safety.

Patients often present with different tissue types along with different degrees of disease. One of the purposes of the hands-on training is learning to recognize these differences and how to change the laser parameters accordingly so that the desired laser-tissue interactions are achieved (Fig. 2).

Step E

The fifth step in LANAP is the compression of the fibrin clot to enhance the healing process. Because laser wounds heal by secondary intention, closer approximation enhances the healing time.

Step F

Following the compression and stabilisation of the clot, the last step of LANAP is refining the occlusion. Occlusion has been considered a greater cofactor in the progression of periodontal disease than smoking. In order to minimize this role, extensive adjustments are made to the dentition.

The patients are then followed for nine to 12 months with routine supra-gingival cleanings and occlusal refinements. No sub-gingival restorative or periodontal probing is done during this time. Only during the final post-operative visit is a periodontal probing done.

The results that are seen from LANAP treatment are very similar to the following cases, where new bone fill can be seen in vertical osseous defects. The bone fill ranges from simple proximal defects to the more complex furcation defects. The hallmark of

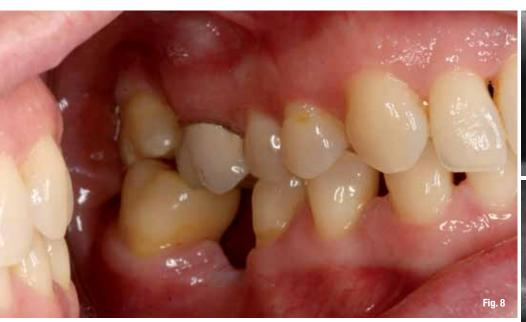

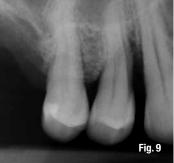

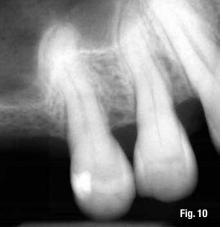

LANAP is pocket reduction, new tissue attachment and a lack of tissue recession.

LANAP case No. 1

The patient in this case was a 40-year-old female patient with a history of lupus, rheumatoid arthritis and Sjögren's syndrome. She was also a smoker. There was generalised deep pocketing as seen in her periodontal charting (Fig. 3).

The extent of the osseous defect is shown on the lingual view of the right quadrant preoperative CBT scan (Fig. 4). The initial post-LANAP evaluation was done at 15 months. Post-operative probing is shown in Figure 5.

The CBT from the lingual view of the right quadrant at 15 months post-operatively is shown in Figure 6. The change in the osseous defects is apparent. Minimal to no recession is shown in the preoperative clinical photograph in Figure 7 and the post-operative in Figure 8.

_LANAP case No. 2

The patient in this case was a 59-year-old male patient, with Type 1 diabetes and a smoker. His periodontal pocketing was 7 mm on the mesial second premolar. The preoperative X-ray is shown in Figure 9 and the 36-month post-LANAP X-ray in Figure 10. The 7 mm pocket had been stable and maintained at 3 mm for the last 36 months.

The LANAP protocol will be 22 years old this year. It is coming of age. It has stood the test of time. There are over 1,000 trained clinicians applying LANAP. They have all been standardized. The uniqueness of the protocol is that whether the doctor is new to LANAP or a veteran "LANAP'er," his results are similar.

During its early stages, early adopters accepted LANAP with anecdotal evidence alone, which was reinforced by the individual successes seen clinically. It was further validated by Dr. Ray Yukna's histological studies in 2003.

As the LANAP multicentre clinical studies move to completion, it would be reasonable to expect to see LANAP become the conventional manner or the standard for the treatment of periodontal disease. It is a very simple but eloquent protocol, one in which the patient has no to minimal discomfort and treatment acceptance is high.

Fig. 8_Post-op photograph.

Fig. 9_Preop X-ray.

Fig. 10_Post-LANAP X-ray at 36 months.

about the author

laser



David Kimmel is a general dentist with a private practice that specializes in laser dentistry and facial enhancements. He holds a mastership from the World Clinical Laser Institute and is a certified instructor for the Institute for Advanced Laser Dentistry that teaches the LANAP protocol. He is also a faculty member for the American Academy of Facial Esthetics and is a

diplomat with American Board of Aesthetic Medicine. You may reach Kimmel at dskimmel@mac.com, (727) 862 8513 or www.floridacenterforlaserdentistry.com.

Editorial note: This article first appeared in the internatinal magazine of laser dentistry, Vol. 3, No. 3, 2011.